# Latest Techniques for Jawline Contouring

Dr. Doris Day Clinical Associate Professor of Dermatology NYU Langone Health New York, NY



#### The Problem of Lower Face Aging

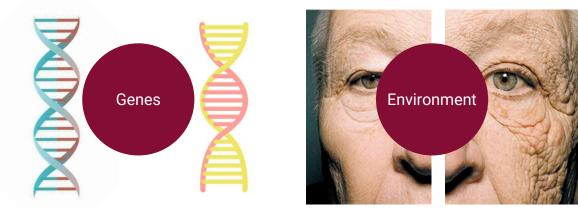





#### **Timeline of Facial Aging**

AGE: 35

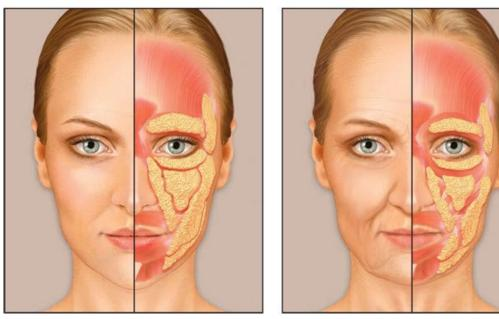

AGE: 45

AGE: 55

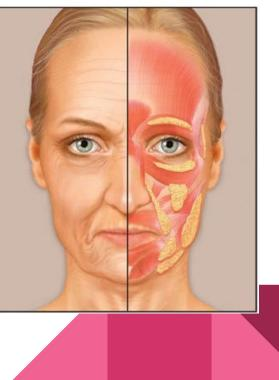

(Grosse Pointe Dermatology, https://grossepointedermatology.com/conditions-treatment/anatomy-of-facial-aging-2/)

#### Bone Structure Changes As We Age

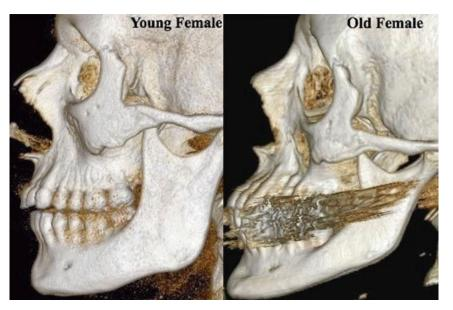

(University of Rochester Medical Center)

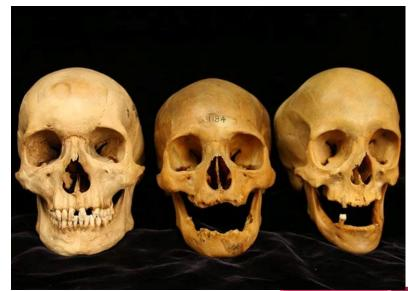

(Nate Lavey, NPR)

#### Neuromodulators

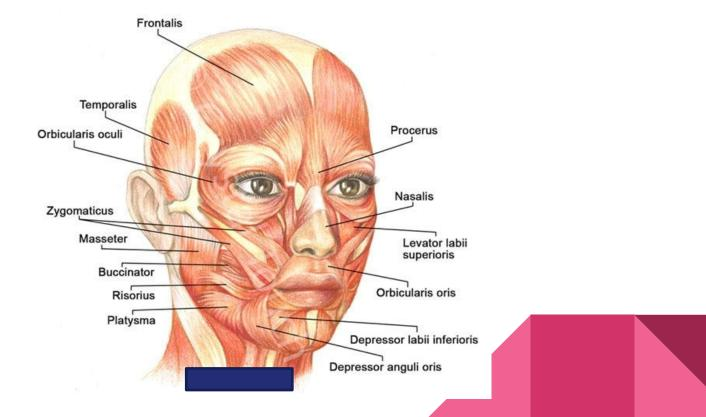

#### **Myomodulators - Filler Selection**

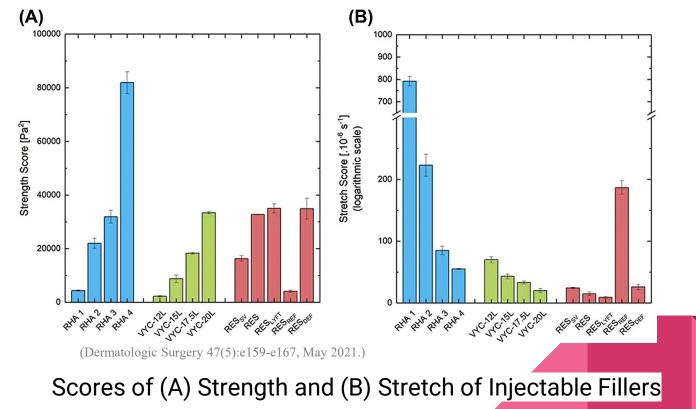

#### **Buccal Fat Removal**

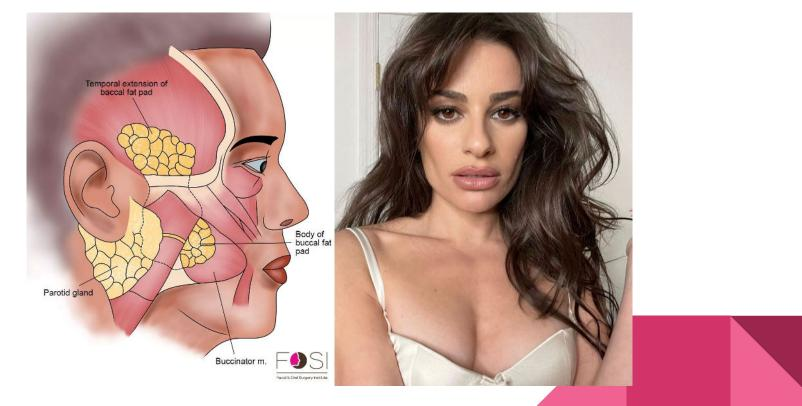

#### Sofwave

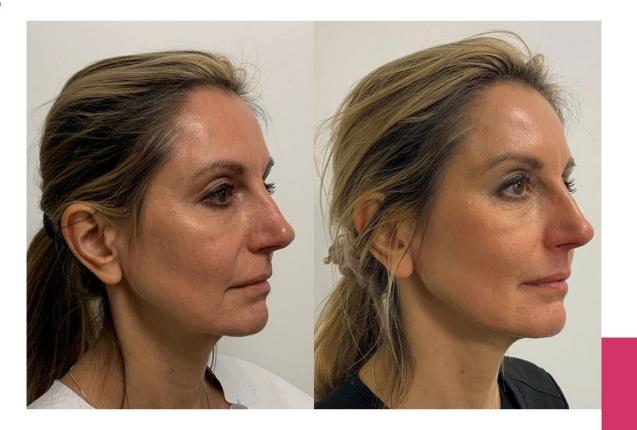

# Before and After (40M)

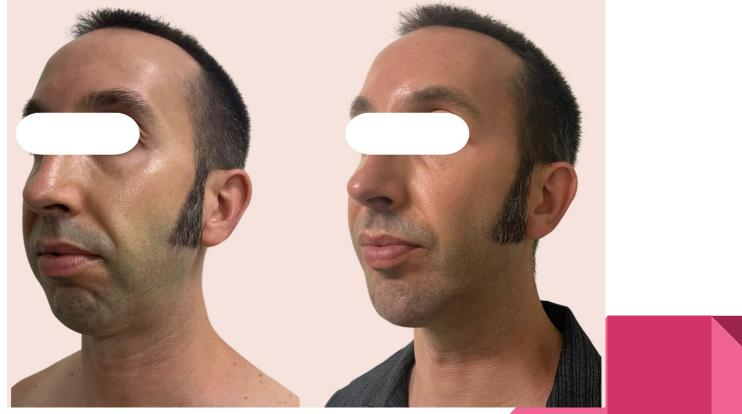

Concern: Weak jawline and receding chin ("chneck")

Goal: Restore jawline contour, build chin to be in line with profile

Approach: 4cc Voluma 1cc Juvederm Ultra Plus 2cc Lyft 0.1cc Xeomin over the course of 2 visits

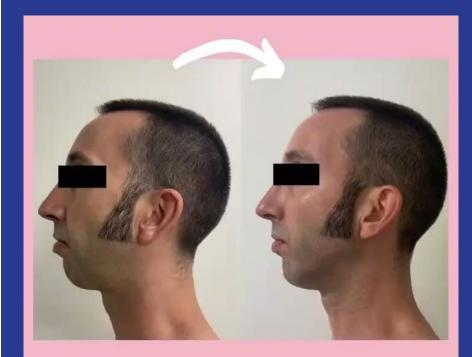



# Before and After (70F)

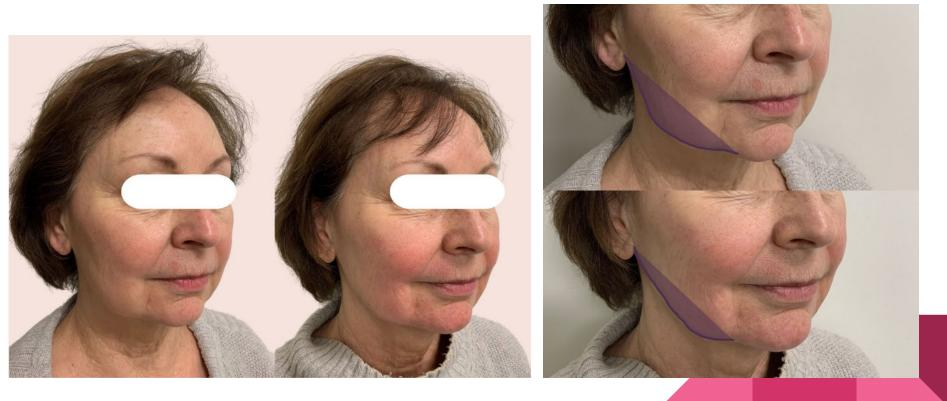

Concern: Jowls and loss of jawline definition

Goal: Reflate near the gonial angle

Approach: 2cc Lyft 1cc Contour over the course of 2 visits

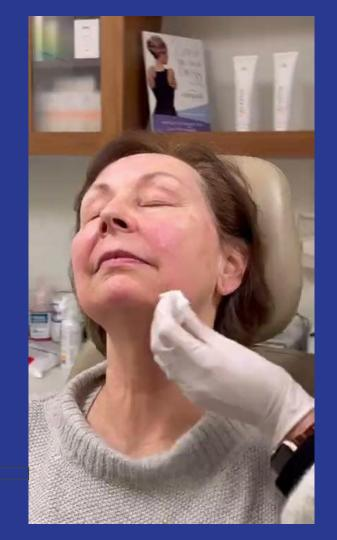

### Before and After (46F)

Concern: Gauntness, particularly in the lower face

Goal: To restore her youthful jawline and highlight her cheekbones

Approach: Sculptra Temples 1cc RHA3 1cc RHA4

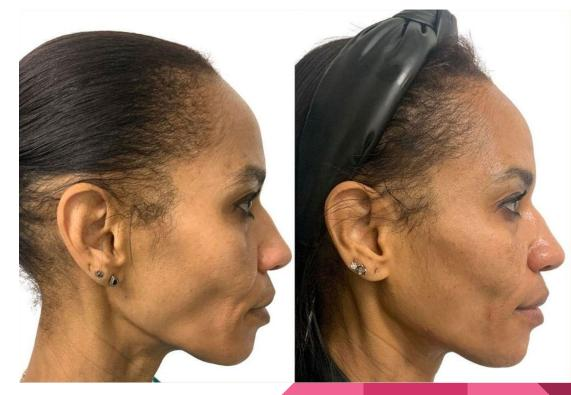

# Before and After (55F)

Concern: Jowls and deepening of nasolabial folds

Goal: Reflate and lift the lower face without adding bulk

Approach: 2cc Restylane to chin Neuromodulator to gonial angle over the course of 2 visits

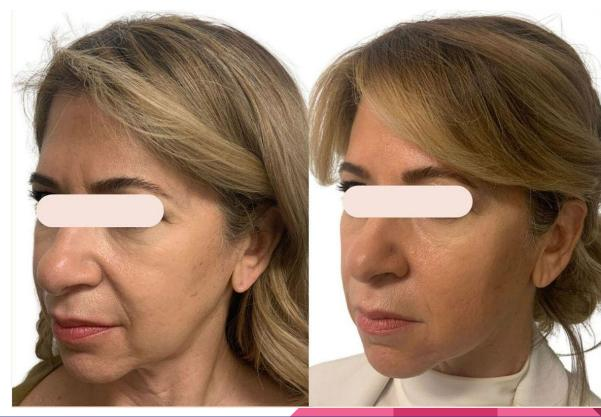

# Before and After (59F)

Concern: Weak jawline and receding chin

Goal: Re-define jawline

Approach: 1.5cc Radiesse 1cc RHA4 1cc RHA1 Over the course of 2 visits

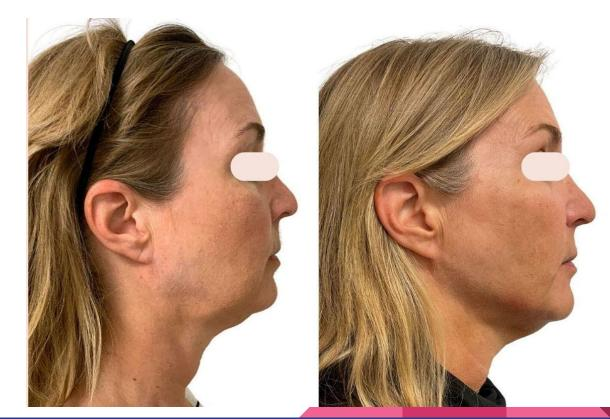

# Before and After (62F)

Concern: Jowls and uneven jawline

**Goal: Reduce Sagging** 

Approach: 2cc RHA2 3cc RHA3 1cc Restylane

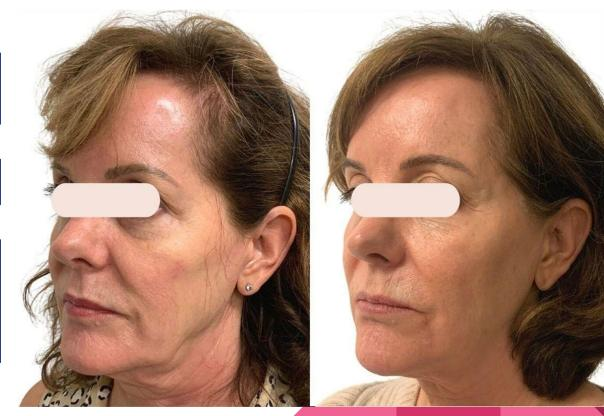

# Before and After (69F)

Concern: Jowls and uneven jawline

Goal: Re-define the jawline and reduce perioral lines

Approach: 1cc Radiesse 1cc Refyne 1cc Voluma 1cc JUP Sculptra Temples

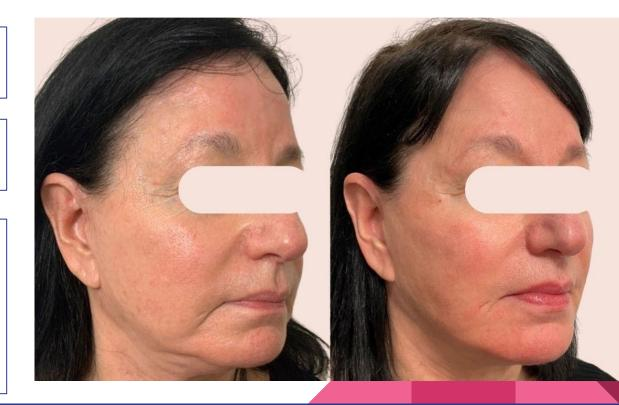

# Before and After (72F)

Concern: Uneven lip protrusion and receding chin

Goal: Balance and rejuvenate

Approach: 2cc RHA3 1cc RHA1 1cc RHA2 Neuromodulator at regular intervals

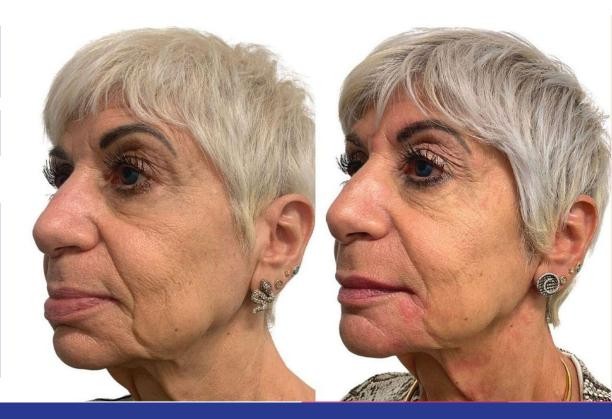

## Before and After (39M)

Concern: Weak chin and jawline

Goal: Restore more masculine jawline and enhance chin

Approach: 1cc RHA2 to chin and perioral region

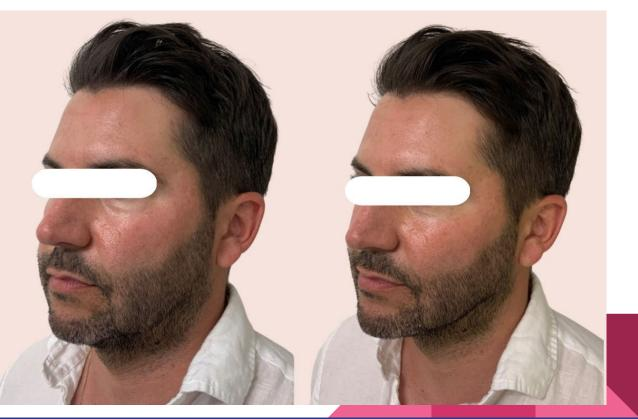

#### **Combination Approach is Best!**



